

Historic, archived document

Do not assume content reflects current
scientific knowledge, policies, or practices

118
Ex 892E

LIBRARY
RECEIVED
NOV 26 1929



BUILD EARLY FOR GOOD GROWTH-7



PREMATURE LOSS OF TEMPORARY TEETH MAY DEFORM THE JAWS



R. C. Willett, Journ. Am. Dental Assn.

29680-B

Deformities and improper closing of permanent teeth, due to loss of temporary molars before permanent bicusps were ready to take their places



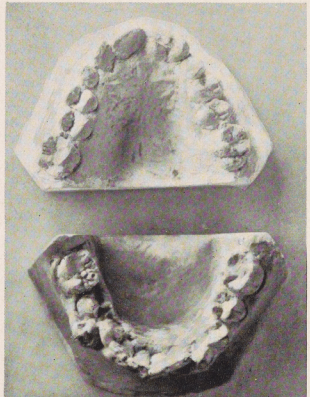

R. C. Willett, Journ. Am. Dental Assn.

Plaster cast of the mouth at the left, showing the irregularity of the teeth, and the flattening of the roof of the mouth



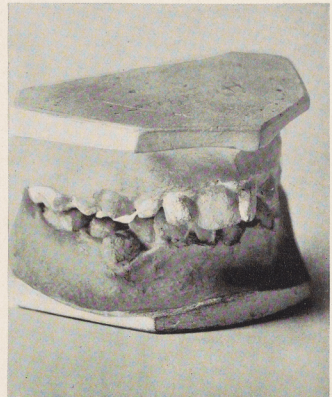

29679-B



R. C. Willett, Journ. Am. Dental Assn.

29681-B

Improper closing of permanent teeth, due to early mouth breathing and premature decay of temporary teeth



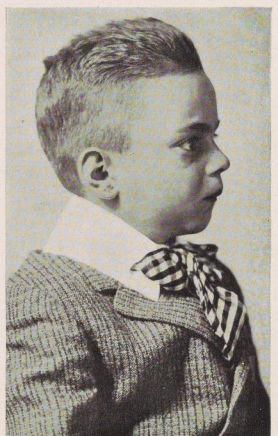

R. C. Willett, Journ. Am. Dental Assn.

Boy at left, after his teeth have been straightened by long and expensive treatment



29698-B

BUILD EARLY TO PREVENT PREMATURE LOSS OF TEMPORARY TEETH

Prepared by Office of Cooperative Extension Work, Extension Service, United States Department of Agriculture, Washington, D. C.